#### Check for updates

#### **OPEN ACCESS**

EDITED BY Lei Huang, Shanghai Jiao Tong University School of Medicine, China

REVIEWED BY Andee Dzulkarnaen Zakaria, Universiti Sains Malaysia, Malaysia Zhiyuan Zhang, Fudan University, China

\*CORRESPONDENCE S. P. Somashekhar drsomashekharsponco@gmail.com

<sup>†</sup>These authors have contributed equally to this work and share first authorship

#### SPECIALTY SECTION

This article was submitted to Surgical Oncology, a section of the journal Frontiers in Oncology

RECEIVED 25 July 2022 ACCEPTED 16 September 2022 PUBLISHED 04 October 2022

#### CITATION

Somashekhar SP, Saklani A, Dixit J, Kothari J, Nayak S, Sudheer OV, Dabas S, Goud J, Munikrishnan V, Sugoor P, Penumadu P, Ramachandra C, Mehendale S and Dahiya A (2022) Clinical Robotic Surgery Association (India Chapter) and Indian rectal cancer expert group's practical consensus statements for surgical management of localized and locally advanced rectal cancer. *Front. Oncol.* 12:1002530. doi: 10.3389/fonc.2022.1002530

#### COPYRIGHT

© 2022 Somashekhar, Saklani, Dixit, Kothari, Navak, Sudheer, Dabas, Goud, Munikrishnan, Sugoor, Penumadu, Ramachandra, Mehendale and Dahiva. This is an open-access article distributed under the terms of the Creative Commons Attribution License (CC BY). The use, distribution or reproduction in other forums is permitted, provided the original author(s) and the copyright owner(s) are credited and that the original publication in this journal is cited, in accordance with accepted academic practice. No use, distribution or reproduction is permitted which does not comply with these terms.

Clinical Robotic Surgery Association (India Chapter) and Indian rectal cancer expert group's practical consensus statements for surgical management of localized and locally advanced rectal cancer

S. P. Somashekhar<sup>1\*†</sup>, Avanish Saklani<sup>2†</sup>, Jagannath Dixit<sup>3†</sup>, Jagdish Kothari<sup>4†</sup>, Sandeep Nayak<sup>5†</sup>, O. V. Sudheer<sup>6†</sup>, Surender Dabas<sup>7†</sup>, Jagadishwar Goud<sup>8†</sup>, Venkatesh Munikrishnan<sup>9†</sup>, Pavan Sugoor<sup>10†</sup>, Prasanth Penumadu<sup>11†</sup>, C. Ramachandra<sup>12†</sup>, Shilpa Mehendale<sup>13</sup> and Akhil Dahiya<sup>13</sup>

<sup>1</sup>Department of Surgical Oncology, Manipal Hospital, Bengaluru, Karnataka, India, <sup>2</sup>Department of Surgical Oncology, Tata Memorial Hospital, Mumbai, Maharashtra, India, <sup>3</sup>Department of GI Surgery, HCG Hospital, Bengaluru, Karnataka, India, <sup>4</sup>Department of Surgical Oncology HCG Hospital, Ahmedabad, Gujarat, India, <sup>5</sup>Department of Surgical Oncology, Fortis Hospital, Bengaluru, Karnataka, India, <sup>6</sup>Department of GI Surgery and Surgical Oncology, Amrita Institute of Medical Science, Kochi, Kerala, India, <sup>7</sup>Department of Surgical Oncology, BL Kapur-Max Superspeciality Hospital, Delhi, India, <sup>8</sup>Department of Surgical Oncology, AOI Hospital, Hyderabad, Telangana, India, <sup>9</sup>Department of Colorectal Surgery, Apollo Hospital, Chennai, Tamil Nadu, India, <sup>10</sup>Department of Surgical Oncology, Bengaluru, Karnataka, India, <sup>12</sup>Department of Surgical Oncology, Bengaluru, Karnataka, India, <sup>12</sup>Department of Surgical Oncology, Kidwai Memorial Institute of Oncology, Bengaluru, Karnataka, India, <sup>12</sup>Department of Clinical and Medical Affairs, Intuitive Surgical, California, CA, United States

**Introduction:** There are standard treatment guidelines for the surgical management of rectal cancer, that are advocated by recognized physician societies. But, owing to disparities in access and affordability of various treatment options, there remains an unmet need for personalizing these international guidelines to Indian settings.

**Methods:** Clinical Robotic Surgery Association (CRSA) set up the Indian rectal cancer expert group, with a pre-defined selection criterion and comprised of the leading surgical oncologists and gastrointestinal surgeons managing rectal cancer in India. Following the constitution of the expert Group, members identified three areas of focus and 12 clinical questions. A thorough review of the literature was performed, and the evidence was graded as per the levels of evidence by Oxford Centre for Evidence-Based Medicine. The consensus was built using the modified Delphi methodology of

consensus development. A consensus statement was accepted only if  $\geq$ 75% of the experts were in agreement.

**Results:** Using the results of the review of the literature and experts' opinions; the expert group members drafted and agreed on the final consensus statements, and these were classified as "strong or weak", based on the GRADE framework.

**Conclusion:** The expert group adapted international guidelines for the surgical management of localized and locally advanced rectal cancer to Indian settings. It will be vital to disseminate these to the wider surgical oncologists and gastrointestinal surgeons' community in India.

#### KEYWORDS

consensus statement, rectal cancer, rectum, low-anterior resection, abdominoperineal resection, local excision, circumferential resection margin, total mesorectal excision

### Introduction

Colorectal cancer (CRC) is the third most common cancer globally and accounted for more than 1.9 million new cases in the year 2020 (10.0% of all cancer cases) (1). More than 60% of cases have been reported from the developed world. Within the colorectum, rectal cancer accounted for more than 730,000 new cases and an estimated 339,000 deaths in 2020 worldwide (1). In India, approximately 37,000 new rectal cancer cases (approximately 22,000 in males and approximately 15,000 in females) were reported in 2020 and the same are expected to reach over 41,500 cases by 2025 (2).

From a treatment perspective, multidisciplinary and multimodality treatment is appropriate for the management of rectal cancer (3). These consensus statements focus on the surgical management of localized and locally advanced rectal cancer; Stage I, II, and III as per the American Joint Committee on Cancer (AJCC), TNM Staging System for Rectal Cancer 8th ed. 2017. For surgical management, there are standard treatment guidelines that are advocated by recognized international bodies (3, 4). Due to the significant disparities and uniqueness of the Indian population, there are limitations and challenges to the direct application of international guidelines in the Indian context.

With these considerations, Clinical Robotic Surgery Association (India Chapter) constituted an Indian rectal cancer expert group to create uniform India-specific guidance for the surgical management of Stage I, II, and III rectal cancer.

# The expert group has used the following definitions for this project

#### Definition of rectal cancer

\* Tumors within 15 cm of the anal verge by endoscopy are classified as rectal cancers for the purpose of this document (notwithstanding, the length may vary based on a number of factors)

#### Staging reference

\* American Joint Committee on Cancer (AJCC), TNM Staging System for Rectal Cancer 8th ed., 2017 (5)

### Materials and methods

#### Selection criteria

Selection criteria for the expert group were: (1) at least 10 years of experience as a specialist in managing rectal cancer and practicing in the public or private healthcare sector, (2) experience with radical rectal surgery approaches with both open as well as minimally invasive techniques, (3) the current location of practice at a tertiary care teaching hospital. Representation from the government and private sectors was encouraged. In addition, the emphasis was placed on equitable representation of all regions/areas of India.

#### Broad question categories

Following the constitution of the expert group, the members identified three broad categories of questions: (1) locoregional and metastatic staging of rectal cancer, (2) restaging after neoadjuvant therapy, and (3) surgical management of localized and locally advanced rectal cancer. A total of twelve (12) clinical questions were defined for these 3 broad categories.

#### Literature review

The expert group conducted an extensive review of the literature on randomized controlled trials, observational studies, reviews, and clinical guidelines that addressed the three broad categories of questions. A systematic search of PubMed and Embase was performed from January 1, 2010 to March 1, 2022. A total of 2125 screened articles were evaluated for their level of evidence, favoring clinical trials, meta-analysis/ systematic reviews, comparative studies, and large registry retrospective studies over single institutional series, retrospective reviews, and peer-reviewed, observational studies. This evidence was graded as per the levels of evidence by the Oxford Centre for Evidence-Based Medicine (6).

#### Drafting consensus statements

The expert group members drafted the consensus statements using the modified Delphi methodology (7). The members extensively discussed the available published clinical evidence and recommendations from international bodies and their reallife experiences as well as practical challenges. Drafts were circulated *via* e-mail to all the experts and multiple rounds of reviews took place. The strength of consensus statements was graded as "strong" or "weak" based on the GRADE methodology (8). The strength of each recommendation was determined by the quality of the evidence, the balance between the desirable and undesirable effects of treatment strategies, uncertainty or variability in values and preferences, and uncertainty about whether the intervention represents a rational use of resources.

#### Definition of consensus

A consensus statement was accepted only if  $\geq$ 75% of the experts were in agreement to the draft consensus statement. A Likert scale was used with 3 possible options: accept completely; accept with minor changes, and reject. Only those statements in which the response was "accept completely" or "accept with minor changes were accepted by the expert group.

### Results: 12 consensus statements

All the 12 consensus statements are listed in Box-1. These recommendations have been graded as strong or weak based on the GRADE framework (8). The quality of evidence has been graded as per the Oxford levels of evidence (6), in which the evidence categories included high quality, moderate quality, low quality, and very low quality.

The treatment algorithm for the surgical management of localized and locally advanced rectal cancer is depicted in Figure 1.

### Discussion

There is no unified guidance document from India which provides specific guidance for the surgical management of rectal cancer. As a result of disparities in access and affordability of various treatment options, there is an unmet need to personalize the standard treatment guidelines advocated by the recognized international physician societies in the Indian context. The expert group set up by the CRSA (India) has customized international guidelines for the surgical management of localized and locally advanced rectal cancer in Indian settings. The final consensus statements on the three broad areas of focus covering 12 clinical questions are summarized below.

#### Broad category: Staging and re-staging

# Q1: What is/are the optimal radiological investigation(s) for the locoregional staging of rectal cancer?

Consensus statement: Rectal cancer protocol (as per the Mercury study). Pelvic high-resolution MRI is the radiological investigation of choice for the locoregional staging of rectal cancer. Endorectal Ultrasound may be considered when differentiating between early T-stages (T1 vs. T2) or where MRI is contraindicated.

Strong recommendation, moderate-quality evidence

Pelvic MRI helps to assess the depth of tumor penetration and the presence/absence of lymph node involvement. Pelvic MRI helps to predict the circumferential resection margin (CRM) preoperatively and can differentiate low-risk patients from high-risk pre-operatively. This has clear implications for disease-free survival and the overall survival of the patients. The Panel recommends that the Pelvic high-resolution MRI must report the tumor length, circumferential location of the tumor, T-stage, Nodal stage, deposits within the mesorectum, Involvement of the mesorectal fascia, suspicious extramesorectal lymph nodes, the extent (mm) of extramural growth or depth of invasion. The primary evidence for pelvic MRI emanates from the Mercury study, which after a 5-year follow up concluded that high-resolution MRI helps predict CRM pre-operatively and predicts the risk of local recurrence and distant metastasis (9). The prospective, multi-center, Mercury II study concurs with the findings of the Mercury study, particularly in the assessment of the low rectal plane and prediction of CRM in this setting (10). Similarly, other retrospective studies have similar results and establish the role of pelvic MRI in optimizing the treatment of these patients (11, 12).

CT scan for the purpose of loco-regional staging has limited evidence and that too doesn't support its use over pelvic MRI and it is not recommended by standard guidelines (3, 13). Endoscopic ultrasound (EUS) has shown disappointing results in the T-staging of rectal cancer (3). In a UK study by Ashraf and colleagues, EUS inaccurately staged rectal cancer in 44.8% of tumors: 32.7% were under-staged and 12.1% were over-staged (14). Further, operator dependence and EUS' inability to fully image high or bulky tumors limit its utility in clinical practice (15, 16). However, this panel believes EUS may have a role in very select settings when differentiating between early T-stages (T1 *vs.* T2) or where MRI is contraindicated. We could not find any Indian study (prospective or retrospective) on this topic.

# Q2: What are the optimal radiological investigations for metastatic staging in known localized-locally advanced disease?

Consensus statement: Chest imaging by CT scan and abdominal imaging by CT or MRI is the radiological investigation of choice for metastatic survey in a known localized/locally advanced rectal cancer case. PET CT is not routinely indicated and may be offered as an option to evaluate equivocal findings on the CT abdomen.

Strong recommendation, low-quality evidence

There is limited prospective evidence from imaging meant for distant staging. A Korean study by Choi and colleagues showed the superiority of CT chest over Chest X-Ray for preoperative detection of lung metastases in rectal cancer (17). The evidence for CT or MRI abdomen is very limited and has primarily emanated from expert opinions (Level 5) (3).

The routine use of PET scan for metastatic imaging is not supported by current evidence, which is very limited. A prospective, Spanish study by Ramos and colleagues concluded that PET had limited utility in staging liver metastases in rectal cancer (18). Usually, PET scan uptake in non-mucinous tumors is good. In Mucinous tumors, its utility is very limited and hence Pelvic MRI + CECT scan abdomen and thorax is a better tool for these patients.

We could not find any Indian study for evaluation of CT chest or CT/MRI abdomen for metastatic staging. A prospective, single, arm from TATA, Mumbai evaluated the role of PET CT in detecting systemic metastatic spread in rectal cancers with lateral pelvic lymph nodes. This study reported that the addition

of PET CT to other imaging modalities led to the detection of additional extra-pelvic metastasis in more than 11% of patients (19). PET CT needs to be used judiciously in carefully selected patients and is not routinely indicated (3).

#### Q3: Should patients be re-staged after neoadjuvant therapy and what are the optimal radiological investigations for re-staging?

Consensus statement: Yes, patients with locally advanced rectal cancer who have received neoadjuvant therapy should be re-staged. Locoregional re-staging should be done by Rectal cancer protocol (as per the Mercury study) and Pelvic high-resolution MRI. CT scan of the thorax and abdomen is not routinely recommended, and it should be offered only to patients who are poor responders to MRI restaging or for those patients who have poorly differentiated tumors.

Strong recommendation, low-quality recommendation

In patients who have undergone neoadjuvant treatment followed by radical resection, there are tumor regression grading systems available- like AJCC/CAP tumor regression grading system, Mandard system, etc. These systems may help guide the management of adjuvant therapy and impact the longterm survival of patients. However, in patients who have only undergone neoadjuvant treatment and not radical resectionaccurate estimation of pCR is a challenge. In the absence of a histological specimen, imaging plays a key role. Endoscopic assessment by Endorectal Ultrasound with cross sectional imaging by pelvic MRI and CT scan of thorax/abdomen help identify patients who are in partial or complete clinical response (20). There is limited prospective evidence from imaging meant for re-staging. Most of the global evidence is retrospective in nature. EUS alone for re-staging has yielded disappointing results in multiple small retrospective studies (challenges include unable to detect tumor foci in patients with normal EUS and unable to detect lymph node involvement) (21, 22). Hence, imaging by pelvic MRI and CT have largely supplanted its use. A retrospective Indian study concluded that unsafe-MRI assessed CRM in an MRI after neoadjuvant therapy was significantly associated with pathological CRM (23). Another retrospective study by the same group at TATA, Mumbai evaluated the accuracy of pelvic MRI for nodal re-staging in 166 locally advanced rectal cancer cases who have undergone neoadjuvant therapy. The study reported a satisfactory negative predictive value, but the positive predictive value was poor, and the accuracy was moderate (24).

For CT abdomen and thorax in re-staging settings, relatively recent retrospective data have shown that these investigations are low-yield in these settings and may not significantly alter the management plan (25, 26). For Indian settings, a 2016 study from TATA Mumbai reported that tumor grade was the most important predictor of disease progression and patients with high grade, poorly differentiated tumors benefit the most from re-staging (27). In the absence of good quality evidence, expert opinions have largely provided the only evidence. At this time, the expert opinions favor the use of the same radiological investigations as were used for initial staging (3).

#### Broad category: Surgical management of localized and locally advanced rectal cancer

# Q4: Is a multidisciplinary team needed for the management of rectal cancer?

Consensus statement: Yes, a multidisciplinary team is needed, as it improves outcomes of management of rectal cancer. A multidisciplinary team including members of the surgery team, medical oncologists, radiation oncologists, gastroenterologists, radiologists, genetic counselors, stoma care counselors, and other teams (like anaesthetist, dietician, rehabilitation medicine specialist), as required, should discuss the management plan.

Strong recommendation, low-quality evidence

The recommendation is based primarily on expert opinions (Level 5) and at this time there is no prospective evidence to support its impact on patient outcomes (3).

# Q5: Which patients are candidates for local excision?

Consensus statement: Local excision may be offered only to select patients with T1N0 disease who don't have high-risk

features. Selection of T1N0 patients for local excision: small (<3 cm) adenocarcinomas limited to <30% of the rectal circumference, within 8 cm from the anal verge, well or moderately differentiated, without lymphovascular invasion, perineural invasion, and tumor budding on tissue biopsy, and no clinical nodal involvement.

Local excision is not an appropriate treatment option for T2 or higher lesions, with the existing evidence.

Strong recommendation, moderate-quality evidence

Local resection is indicated only for a select group of patients with T1N0 disease (3). Amongst local excision techniques for rectal cancer, conventional transanal local excision has given way to transanal endoscopic microsurgery (TEMS) and minimally invasive techniques, primarily due to better visualization and access to proximal tumors (28, 29). The DUTCH trial by de Graaf and colleagues compared TEMS to radical rectal surgery in T1N0 tumors and reported significantly higher local recurrence rates for TEMS (24% vs. 0%), although they did show improvement in some perioperative outcomes like blood loss and length of hospital stay (30). Several other observational studies have reported a substantially increased risk of local recurrence with TEMS, necessitating salvage abdominoperineal resection, and pelvic exenteration in some cases, leading to compromised clinical outcomes (31–33).

There is emerging evidence for the role of TEMS after neoadjuvant chemoradiotherapy in T1N0 as well as T2N0 tumors. An Italian group in 2006 published findings of their

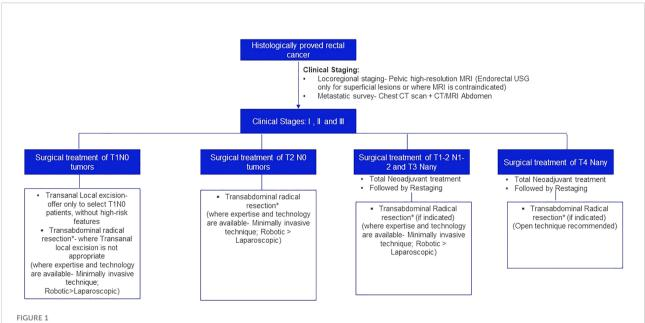

Treatment algorithm for the surgical management of localized and locally advanced rectal cancer. \*Principles of Transabdominal radical resection: For third rectal cancer, tumor-specific mesorectal/partial mesorectal margin. A circumferential resection margin of >2 mm is recommended. For mid and lower third rectal cancer, Total Mesorectal Excision (TME) is recommended. 2 cm distal resection margin is desirous; 1 cm is acceptable and in patients who have recived neoadjuvant chemoradiation sub-centimeter margin may be acceptable. The mucosal margin should be greater than the mesorectal margin. A circumferential resection margin of >2 mm is recommended.

randomized controlled trial evaluating TEMS vs. laparoscopic resection following neoadjuvant therapy in T2N0 low rectal cancers and reported comparable local recurrence rates and survival at a follow-up of 3 years (34) and their findings were similar when they published an update with minimum 5-years follow up (35). The multicentric CARTS study evaluated longterm oncological outcomes and health-related quality of life (HRQL) in patients with cT1-3N0M0 rectal cancer who underwent neoadjuvant chemoradiotherapy (CRT) followed by TEMS. Two-thirds of patients underwent TEMS after CRT and reported acceptable oncological outcomes and quality of life, but 22-50% of patients reported varying degrees of bowel dysfunction. Also, one-third had to undergo radical surgery (36). A 2021 metanalysis of randomized controlled trials of TEMS vs. radical surgery concludes that in T1N0 patients may be offered TEMS, but in locally advanced cases radical surgery remains the mainstay (37).

An additional approach been evaluated in clinical trials aims at comparing TEMS to radical surgery after patients have received a short course of radiotherapy. The 2021 UK TREC randomized controlled trial with 55 patients reported significantly higher levels of organ preservation with TEMS with lower morbidity and a trend towards improved quality of life (38). A larger STAR-TREC randomized controlled trial is further studying oncological outcomes with this approach.

Specifically, for India, the authors could find only one study from India, which had evaluated local excision in early-stage rectal cancer. This prospective study enrolled 36 benign rectal polyps and 12 malignant rectal cancer cases and didn't report any local recurrence in malignant cases with a follow-up ranging from 1 to 3 years (39).

#### Q6: What is the optimal radical resection approach for upper, middle, and lower rectal lesions in localized and locally advanced rectal cancer?

Consensus statement: For upper third rectal cancer, tumorspecific mesorectal/partial mesorectal excision is recommended with a distal resection margin of 5 cm. The mucosal margin should be greater than the mesorectal margin. A circumferential resection margin of >2 mm is recommended. Post resection, grade, and quality of TME should be assessed.

For mid and lower third rectal cancer Total Mesorectal Excision (TME) is recommended. 2 cm distal resection margin is desirous, 1 cm is acceptable, and in patients who have received neoadjuvant chemoradiation sub-centimeter margin may be acceptable. The mucosal margin should be greater than the mesorectal margin. A circumferential resection margin of >2 mm is recommended. Post resection, grade, and quality of TME should be assessed.

Strong recommendation, high-quality evidence

The question of the plane of resection in radical rectal surgery has been primarily addressed by two prospective

studies, one from the UK (MRC CR07-NCIC-CTG CO16) and the second one from the Germany (CAO/ARO/AIO-04, a Phase 3 randomized controlled trial) (40, 41). Both the studies concluded the plane of resection (mesorectal *vs.* muscularis propria) is an independent predictor of local recurrence and the mesorectal plane has lower local recurrence rates as well as improved survival.

A tumor-specific mesorectal excision with a distal 5-cm mesorectal resection margin is sufficient for upper rectal cancer. Studies that have examined the mesorectum of resected upper rectal cancer have shown that lymph node metastasis in the mesorectum is rare beyond 5 cm distal to the mucosal edge of the tumor (42, 43). Mesorectal excision beyond 5 cm distal to the tumor may result in an increased risk of anastomotic leakage without any oncologic benefit (44). With respect to the length of the distal resection margin, the practice has evolved over the years. A distal margin of 2 cm or more was considered adequate in the 1980s, which decreased to 1cm and now even a sub-centimeter distal resection margin after preoperative neoadjuvant chemoradiation is considered to offer acceptable oncological outcomes (45). A 2019 study from TATA Mumbai concluded that for middle and low rectal cancers, the overall, local, and systemic recurrence rates were found to be similar in all distal resection margin groups (6 mm, 6-10 mm, >10 mm) (45).

The decision of offering low anterior resection (LAR) for upper rectal cancer is very established and the panel has chosen not to delve into this question. A prospective case series by Enker et al. in 1999 was one of the largest to report perioperative and long-term outcomes of LAR in localized and locally advanced rectal cancer (46). This study analyzed 681 consecutive LAR cases, more than 58% of these were in the middle rectum, approximately 21% were upper rectal cases and the rest were low rectal cases. The study reported a 5-year overall survival of >80% for LAR, with a local recurrence rate of 10% (46).

For middle and lower rectal cancers, evidence for comparison of LAR vs. abdominoperineal resection (APR) is lacking. The majority of the existing evidence has emanated from prospective non-comparative studies or retrospective comparative studies. A 2013 Korean study retrospectively compared APR (n=402) to LAR (n=402) for lower rectal cancers and reported CRM positivity to be a more frequent risk with APR (1.6-fold) and was significantly associated with local and systemic recurrence (47). The Swedish cancer registry trial analyzed >13,000 patients, more than 50% of these were LARs and approximately 25% were APRs. The 5-year relative survival rate for LAR was 70%, whereas it was approximately 60% for APR (48). In addition, a pooled analysis of 5 European trials with more than 3500 APR cases reported that APR, as a procedure itself, is associated with an increased risk of recurrence and death (49). A systematic review by How and colleagues reported significantly lower recurrence rates and better survival with LAR as compared to APR (50). In terms

10.3389/fonc.2022.1002530

of quality of life, prospective and retrospective comparative studies have reported improved outcomes with LAR as compared to the APR (51, 52). The NSABP R-04 randomized controlled trial published the patient-reported outcomes for APR as compared to the LAR. Sexual and micturition-related symptoms were significantly worse in the APR group (52).

#### Q7: What is the optimal radical resection approach for very low-lying rectal cancer including those involving the sphincter?

Consensus statement: In specialized centers, sphincter preservation is feasible in most cases when the rectal tumor is located 2 cm above the anorectal ring. Sphincter preservation can be carried out with acceptable anorectal function and oncologic outcome by using the technique of ultra-low anterior resection or intersphincteric resection (ISR). An APR may be prudent in patients who have infiltration of the external anal sphincter or levator ani muscles, impaired preoperative anal sphincter function, and body habitus or pelvic anatomy that makes sphincter preservation technically challenging. In spite of some publications observing a possible benefit in terms of reduction in CRM involvement, iatrogenic perforations, or local recurrence, there is not enough evidence to affirm the superiority of ELAPE compared to conventional APE in terms of oncological results. Extralevator abdominoperineal resection (ELAPE) may be offered as an alternative to APR to carefully identified patients with documented levator involvement on MRI.

Weak recommendation, moderate-quality evidence

Sphincter-preserving resection as the procedure of choice in rectal cancer has been validated by several studies. Although there are no randomized trials, many comparative studies have reported that sphincter preservation provides similar shortand long-term oncologic outcomes compared with abdominoperineal resection (53, 54). In addition, quality of life may be significantly more improved with sphincter preservation than with APR, although the anorectal function is not always perfect in patients treated with sphincter-preserving procedures (55).

The ultralow anterior resection removes the rectum en bloc near the attachment point at the puborectalis for tumors located 1 to 2 cm above the dentate line (56). For ultralow rectal cancer, the absence of the mesorectum in the most distal portion is the key to the interest in removing the internal sphincter to widen the CRM unless the tumor has invaded the external sphincter. ISR facilitates the achievement of a negative distal resection margin by transanal division and resection of all or part of the internal anal sphincter (57). Rullier et al. analyzed the oncologic outcome of ISR in tumors located between 1.5 and 4.5 cm from the anal verge and reported that complete microscopic resection was possible in 89% of the cases, with a local recurrence rate of 2% (58). The incidence of major fecal incontinence is higher in the ISR group with similar overall survival and disease-free survival rates when compared to ULAR (59, 60).

ELAPE technique involves a wider tissue removal and, as some studies have shown, also a reduction in CRM involvement or intraoperative perforation (61). Chen et al. describe the lower intraoperative perforation rate of ELAPE than APE (RR =0.52, P=0.002), without significant differences of CRM involvement (RR =0.72, P=0.10) and local recurrence rate [(odds ratio (OR) =0.55, P=0.17)] (62). Negoi et al. describe similar results concluding that ELAPE significantly lessens the intraoperative perforation incidence, with no benefits in regard to CRM infiltration and local recurrence rate (63). The Spanish study did not find differences between APE and ELAPE in terms of CRM involvement (13.1% vs. 13.6%; P=0.846), intraoperative tumor perforation (7.9% vs. 7.7%; P=0.902) and local recurrence rate at 2 years (2.7% vs. 5.6%; P=0.664) (64). Similarly, Zhou et al. published a meta-analysis in 2015 and did not find differences in those criteria either (65).

Nevertheless, other authors showed the lower intraoperative perforation rate and local recurrence in ELAPE compared to conventional APE, with greater CRM involvement in the conventional APE group without statistical significance (66). Moreover, overall survival and progression-free survival were similar between groups, even after that survival was analyzed according to TNM stage, T stage, N stage, and with or without neoadjuvant chemoradiotherapy.

ELAPE requires the removal of more perirectal tissue and may increase the chance of injury to the pelvic and perineal nerves, which may increase the occurrence of postoperative complications such as sexual dysfunction, urinary retention, and chronic perineal pain. Based on the study of pelvic anatomy and postoperative complications, Han et al. considered that it is not necessary to remove the entire levator ani muscle if a tumor is limited to one sidewall, or the tumor is staged as T3 (67). This requires the assurance of preoperative magnetic resonance imaging (MRI) evaluation of rectal cancer and the extent of tumor invasion to the rectal wall. The concept of individualized ELAPE surgery endorses the extent of surgical resection as determined by precise preoperative MRI imaging (68).

# Q8: Which is the most optimal technique (open or laparoscopic or robotic-assisted) for transabdominal TME?

Consensus statement: (a) Transabdominal TME for T1-T3, non-obstructing rectal cancer can be performed either by open, laparoscopic, or robotic-assisted techniques; based on access to such techniques, surgeon preference, and skills. For T4, obstructing rectal cancer; an open technique is preferred. (b) If expertise and technology are available; for indicated cases, minimally invasive surgery (MIS) techniques offer comparable oncological outcomes as compared to open techniques. MIS techniques, particularly roboticassisted surgery, also offer a better field of vision. (c) Of the two MIS techniques, the robotic-assisted technique offers superiority over laparoscopic surgery in patients with high BMI, male pelvis, and where sphincter preservation is contemplated. (d) A multicentric study from India (prospective in nature, if feasible) is needed to analyze the perioperative, functional, and oncological outcomes of open, laparoscopic, and robotic-assisted surgery for radical rectal resection.

Strong recommendation, moderate-quality evidence

The authors could find only two studies where the three approaches (open, laparoscopic, robotic-assisted) have been evaluated together in a single study. A 2016 single-centric retrospective comparison of 300 patients, across the three techniques, reported similar CRM involvement and lymph node harvest (69). A 2020 single-centric Indian study that analyzed a total of 100 cases (25 open, 25 laparoscopic, and 50 robotic) showed robotic-assisted surgery had a trend towards improved TME completeness and CRM (70).

When reviewing studies that have evaluated two approaches, some studies have found the laparoscopic approach to be comparable to the open approach in terms of short and longterm outcomes (Color II study group and COREAN trial) (71, 72). Whereas in other studies, the laparoscopic approach has reported inferior outcomes in terms of TME completeness and CRM (ACOSOG Z6051 RCT and ALaCaRT RCT) (73, 74). There are limited prospective studies that have compared open to roboticassisted techniques. The highest level of evidence comes from an Indian RCT in 2015 with 50 cases, 25 each of open and roboticassisted approaches. The study reported shorter hospital stay, zero conversion rate, and higher lymph node yield with the robotic approach (75). In real-world evidence studies, robotic-assisted surgery vs. open has demonstrated longer surgery times, but shorter hospital stays as well as lower blood loss and comparable rates of anastomotic leaks (76-78).

Studies evaluating robotic-assisted surgery versus laparoscopic surgery have also reported mixed results, favoring robotic or showing comparable outcomes. The Robotic vs. Laparoscopic Resection for Rectal Cancer (ROLARR) trial, with the primary endpoint of conversion rate, did not identify any significant difference between robotic arm versus laparoscopic arm, whereas a subgroup analysis did indicate an advantage of robotic surgery in males (79). However, an analysis of the impact of the learning curve reported that the majority of surgeons in the ROLARR trial were experts in laparoscopic surgery whereas those in the robotic arm were still in their learning curve (80). The real-world evidence is considered more representative of routine clinical practice, without bias of learning curve in patient inclusion. A propensity-matched analysis of the National Clinical Database in Japan included more than 2800 patients and reported a significantly lower conversion rate in the robotic arm as compared to the laparoscopic arm (81). Similarly, a meta-analysis of >19,700 patients reported a significantly lower conversion rate with the robotic approach (82). Specifically, in Indian settings, a propensity score-matched analysis showed similar perioperative outcomes, but significantly lower morbidity with the robotic-assisted approach (83). A meta-analysis and systematic review by Milone and colleagues in 2022 included 70 studies from different surgical specialties with 14,329 procedures (6472 robotic and 7857 laparoscopic). The robotic approach was associated with a reduced risk of conversion (OR 1.53, 95% CI 1.12-2.10, p = 0.007). The analysis of the procedures performed by "expert surgeons" showed a statistically significant difference in favor of robotic surgery (OR 1.48, 95% CI 1.03-2.12, p = 0.03). A reduced conversion rate due to adhesions with the robotic approach was observed in patients undergoing colorectal cancer surgery (OR 2.62, 95% CI 1.20-5.72, p = 0.02) (84).

#### Q9: For radical rectal resections, where should the inferior mesenteric artery be ligated (high tie or low tie)?

Consensus statement: In the majority of cases, the low tie is appropriate. In select cases where clinically suspicious lymph nodes are present at the level of the inferior mesenteric artery, a high tie is indicated.

Strength of recommendation: Strong recommendation, moderate-quality evidence

The high tie *vs.* low tie RCT provides level 1 evidence for this question, it analyzed 215 patients. The long-term survival results, 5-year disease-free survival rate, and 5-year overall survival, did not differ between the two groups (85). Similar findings were recorded in a 2020 meta-analysis of RCTs (86). In terms of functional outcomes, a 2021 meta-analysis showed significantly improved genitourinary and bowel symptoms with a low tie (87).

# Q10: What is the method of choice in assessing anastomotic perfusion in radical rectal resection surgery with anastomosis?

Consensus statement: Clinical assessment to check anastomotic integrity should be done routinely. This may be supplemented with an assessment of perfusion by indocyanine green dye

Strength of recommendation: Strong recommendation, lowquality evidence

The only prospective evidence for use of indocyanine green (ICG) dye comes from a single-center Indian study in 2021 (88). Assessment of perfusion by ICG dye led to changes in the decision of the surgical team in more than 85% of cases.

# Q11: What is the current status of Transanal total mesorectal excision (t-TME) in radical rectal surgery in Indian settings?

Consensus statement: t-TME cannot be recommended as a routine practice in Indian settings with the existing evidence. There is a need for feasibility studies in Indian settings followed by comparative studies.

Strong recommendation, moderate quality evidence

Transanal TME (t-TME) was introduced as an alternate approach for distal rectal tumors and preliminary studies have hypothesized that t-TME may aid better dissection of the mesorectal fascia plane in low rectal tumors, especially in obese patients and in a narrow, irradiated pelvis (89–92). Denost et al. reported that under direct vision t-TME is beneficial for margin status (93), similarly, other small retrospective studies in the early and middle 2010s reported improved quality of operative specimens and reduced CRM involvement as compared to laparoscopic transabdominal TME (89–92).

Multiple, small retrospective studies have evaluated the learning curve of t-TME. A single-centric Polish study in 2020 reported a learning curve of 40 cases to achieve t-TME proficiency (94). Intra-operative adverse events like a purse string failure, gas embolism, and bowel wall perforation have been reported, the Polish group observed stabilization of these intra-operative adverse events around the 35th case (94). Koedam et al. in a single center analysis of 138 t-TME cases, also reported a learning curve of 40 cases (95) whereas a group from Florida in 2020 noted it to be 45-51 cases (96).

In the period between 2017-early 2022, the authors note a significant spurt in a number of comparative (RCTs/prospective/ retrospective) studies for t-TME. Our analysis indicates more than 25% of comparative studies (evaluating various surgical approaches in localized and locally advanced rectal cancer) were dedicated to t-TME. The multicentric RCT evidence is certainly lacking for t-TME. To bridge this data gap, multicentric COLOR III RCT and GREECAR RCT comparing transanal TME to laparoscopic TME for mid and low rectal cancer is ongoing and expected to report their preliminary results soon (97). A Chinese meta-analysis found that t-TME was associated with a lower conversion rate and shorter operative time with no difference in the rate with post-op complications, the quality of life including anal function when compared to laparoscopic arm (98). Longterm results of the Bordeaux RCT that randomized 100 patients to either t-TME or laparoscopic dissection and noted lower CRM positivity with the t-TME approach, but did not report any difference in the 5-year local recurrence rate (3% with t-TME vs. 5%, p 0.3) (93). An RCT from China evaluated pathological outcomes after t-TME (n=128) versus laparoscopic TME (n=133) and did not report any difference, a positive CRM was detected in 2 cases in each group (99). A prospective, nonrandomized, comparative analysis of 58 cases from two centers reported comparable oncological outcomes between t-TME and laparoscopic conventional TME (100). The largest single-arm study to date includes results from the international t-TME registry, which noted t-TME to be an oncologically safe and effective technique that has acceptable short-term clinical outcomes (101).

Several retrospective studies comparing robotic surgery and t-TME for rectal cancer have revealed that they are equivalent per short-term outcomes and/or histopathological outcomes

(102, 103). According to the study by Lee et al. comparing the short-term postoperative outcomes and pathological outcomes of robotic and t-TME for mid- and low-rectal cancer were closely comparable (102). The distal margin tumor involvement was observed more frequently in the t-TME group (1.8% vs. 0.3%; P = 0.051) as opposed to the robotic group, despite the longer length to the distal margin (16.9 mm vs. 15.1 mm; P = 0.097). The significance of the transanal approach will endure, particularly in cases with difficulty via the transabdominal approach, whether open, laparoscopic, or robotic (104). Recently, transanal use of robotic platforms has been reported to reduce the limitations of the ergonomics of single-port surgery (105-108). Furthermore, with the advent of robotic platforms designed for single-port surgery, robotic transanal surgery has been expected to overcome the limitations of single-port surgery. While these approaches might not be mutually exclusive, a combination of the modalities might lead to better outcomes, including NOTES. Although not directly related to TME, the importance of the transanal endoscopic approach might become more prominent in the near future. With the widespread adoption of the watchand-wait strategy in the treatment of rectal cancer (109), local excision following chemoradiotherapy (CRT) to remove residual tumors and evaluate the effect of CRT has gained ground (110). The role of local excision will thus be more important in the treatment of rectal cancer and this approach will become an essential procedure for colorectal surgeons.

Considering the existing evidence, guidelines and consensus statements have advocated the use of t-TME in highly selected cases. The 2018 St. Gallen consensus on t-TME carefully identifies patients for t-TME and advocates a minimum learning curve of 20 cases performed within about 2 years (111). The 2019 American Society of Colon and Rectal Surgeons Clinical Practice Guidelines for rectal Cancer does not recommend the use of t-TME in routine practice due to a lack of established oncological outcomes and long-term followup (4).

Norwegian Colorectal Cancer Registry recently published t-TME outcomes in the British Journal of Surgery with the unexpectedly high rate of early multifocal local pelvic recurrence which has led to a national moratorium on t-TME for rectal cancer in Norway (112). Also, there was a high incidence of urethral injuries occurring during both the learning curve and in established practice, the unexpected incidence of carbon dioxide embolism, and high rates of morbidity during the learning curve, even within a structured national training program (112). Given the concerns raised, and while awaiting the results of the COLOR III trial, the Association of Coloproctology of Great Britain and Ireland (ACPGBI) have notified NICE of the safety concerns of t-TME. Pending further guidance, the ACPGBI and Getting It Right First Time (GIRFT) are recommending a considered pause for re-evaluation and consolidation of evidence of the t-TME approach to resecting

r. (o.	Clinical Question	Consensus statement	Strength of recommendatio and quality of evidence
	What is/are the optimal radiological investigation(s) for the locoregional staging of rectal cancer?	Rectal cancer protocol (as per the Mercury study) Pelvic high-resolution MRI is the radiological investigation of choice for the locoregional staging of rectal cancer. Endorectal Ultrasound may be considered when differentiating between early T-stages (T1 <i>vs.</i> T2) or where MRI is contraindicated.	Strong recommendation moderate quality evidence
	What are the optimal radiological investigations for metastatic staging in a known localized-locally advanced disease?	Chest imaging by CT scan and abdominal imaging by CT or MRI is the radiological investigation of choice for metastatic survey in a known localized/locally advanced rectal cancer case. PET CT is not routinely indicated and may be offered as an option to evaluate equivocal findings on the CT abdomen.	Strong recommendation low-quality evidence
	Should patients be re-staged after neoadjuvant therapy and what is/are the optimal radiological investigation(s) for re-staging?	Yes, patients with locally advanced rectal cancer who have received neoadjuvant therapy should be re-staged. Locoregional re-staging should be done by Rectal cancer protocol (as per the Mercury study), and Pelvic high-resolution MRI. CT scan of the thorax and abdomen is not routinely recommended, and it should be offered only to patients who are poor responders to MRI restaging or for those patients who have poorly differentiated tumors.	Strong recommendation low-quality evidence
	Is a multidisciplinary team needed for the management of rectal cancer?	Yes, a multidisciplinary team is needed, as it improves outcomes of the management of rectal cancer. A multidisciplinary team including members of the surgery team, medical oncologists, radiation oncologists, gastroenterologists, radiologists, genetic counselors, stoma care counselors, and other teams (like anaesthetist, dietician, rehabilitation medicine specialist), as required, should discuss the management plan.	Strong recommendation low-quality evidence
	Which patients are candidates for local excision?	Local excision may be offered only to select patients with T1N0 disease who don't have high-risk features. Selection of T1N0 patients for local excision: small (<3 cm) adenocarcinomas limited to <30% of the rectal circumference, within 8 cm from the anal verge, well or moderately differentiated, without lymphovascular invasion, perineural invasion, and tumor budding on tissue biopsy, and no clinical nodal involvement. Local excision is not an appropriate treatment option for T2 or higher lesions, with the existing evidence.	Strong recommendation high-quality evidence
	What is the optimal radical resection approach for upper, middle, and lower rectal lesions in localized and locally advanced rectal cancer?	For upper third rectal cancer, tumor-specific mesorectal/partial mesorectal excision is recommended with a distal resection margin of 5 cm. The mucosal margin should be greater than the mesorectal margin. A circumferential resection margin of >2 mm is recommended. Post resection, grade, and quality of TME should be assessed. For mid and lower third rectal cancer Total Mesorectal Excision (TME) is recommended. 2 cm distal resection margin is desirous; 1 cm is acceptable and in patients who have received neoadjuvant chemoradiation sub-centimeter margin may be acceptable. The mucosal margin should be greater than the mesorectal margin. A circumferential resection margin of >2 mm is recommended. Post resection, grade, and quality of TME should be assessed.	Strong recommendation high-quality evidence
	What is the optimal radical resection approach for very low-lying rectal cancer including those involving the sphincter?	In specialized centers, sphincter preservation is feasible in most cases when the rectal tumor is located 2 cm above the anorectal ring. Sphincter preservation can be carried out with acceptable anorectal function and oncologic outcome by using the technique of ultra-low anterior resection or intersphincteric resection (ISR). An APR may be prudent in patients who have infiltration of the external anal sphincter or levator ani muscles, impaired preoperative anal sphincter function, and body habitus or pelvic anatomy that makes sphincter preservation technically challenging Extralevator abdominoperineal resection (ELAPE) may be offered as an alternative to APR to carefully identified patients with documented levator involvement on MRI.	Weak recommendation moderate quality evidence
	Which is the most optimal technique (open or laparoscopic or robotic- assisted) for transabdominal TME?	<ul> <li>8a.</li> <li>Transabdominal TME for T1-T3, non-obstructing rectal cancer can be performed either by open, laparoscopic, or robotic-assisted techniques; based on access to such techniques, surgeon preference, and skills.</li> <li>For T4, obstructing rectal cancer; an open technique is preferred.</li> <li>8b.</li> <li>If expertise and technology are available; for indicated cases, minimally invasive surgery (MIS) techniques offer comparable oncological outcomes as compared to open techniques. MIS techniques, particularly robotic-assisted surgery, also offer a better field of vision.</li> <li>8c.</li> </ul>	Strong recommendation moderate-quality evidence

		Of the two MIS techniques, the robotic-assisted technique offers superiority over laparoscopic surgery in patients with high BMI, male pelvis, and where sphincter preservation is contemplated. <b>8d.</b> A multicentric study from India (prospective in nature, if feasible) is needed to assess the perioperative, functional, and oncological outcomes of open, laparoscopic, and robotic-assisted surgery for radical rectal resection.	
€.	For radical rectal resections, where should the inferior mesenteric artery be ligated (high tie or low tie)?	In the majority of cases, a low tie is appropriate. In select cases, when clinically suspicious lymph nodes are present at the level of the inferior mesenteric artery, a high tie is indicated.	Strong recommendation, moderate-quality evidence
0.	What is the method of choice in assessing anastomotic perfusion in radical rectal resection surgery with anastomosis?	Clinical assessment to check anastomotic integrity should be done routinely. This may be supplemented with an assessment of perfusion by indocyanine green dye.	Strong recommendation, low-quality evidence for dye
11.	What is the current status of Transanal total mesorectal excision (t-TME) in radical rectal surgery in Indian settings?	t-TME cannot be recommended in Indian settings with the existing evidence. There is a need for feasibility studies in Indian settings followed by comparative studies.	Strong recommendation, moderate quality evidence
12.	Is the wait-and-watch approach appropriate for low-lying rectal cancer patients who are in clinical complete response to neoadjuvant therapy?	Wait and watch approach after clinical complete response to neoadjuvant therapy cannot be advocated for routine practice with the existing evidence. This approach may be offered as an alternate option to patients who require permanent stoma or are very frail. These patients should have a clinically complete response on rectal examination, endoscopy, and MRI. A multidisciplinary team should ensure complete monitoring of these patients. Patients need to be adequately counseled for strict adherence to strict follow-ups. A special consent form needs to be devised to avoid future litigation.	Strong recommendation, moderate-quality evidence

rectal cancer (113). The ACPGBI Executive accepts that some of these recommendations are based on pragmatic common sense rather than hard evidence, especially as the learning curve for the safe independent practice of t-TME has yet to be established. The 2022 rapid guidelines by United European Gastroenterology and the European Association for Endoscopic Surgery state, with the existing evidence, t-TME cannot be recommended over laparoscopic or robotic TME for low rectal cancer (114).

#### Q12: Is the wait-and-watch approach appropriate for low-lying rectal cancer patients who are in clinical complete response to neoadjuvant therapy?

Consensus statement: Wait and watch approach after clinical complete response to neoadjuvant therapy cannot be advocated for routine practice with the existing evidence. This approach may be offered as an alternate option to patients who require permanent stoma or are very frail. These patients should have a clinically complete response after rectal examination, endoscopy, and MRI. A multidisciplinary team should ensure complete monitoring of these patients. Patients need to be adequately counseled for strict adherence to strict follow-ups. A special consent form needs to be devised to avoid future litigation.

Strong recommendation, moderate-quality evidence

The question of the "wait-and-watch" approach is only relevant for patients who have a clinical complete response, cCR, to neoadjuvant treatment for localized and locally advanced rectal cancer.

There is no level 1 evidence (RCT) or large non-randomized comparative studies for delaying radical resection in these sets of patients. The International Watch & Wait Database (IWWD) presents the largest case series of patients treated with the wait and watch approach, it included data from 47 institutes across 15 countries (109). Patients with rectal cancer in whom the standard of care, TME surgery, was omitted after neoadjuvant therapy was included. For identification of a cCR after neoadjuvant therapy, endoscopy was performed in 88.5% of cases. Chemoradiation was the most commonly used neoadjuvant therapy (91.4%). In 2018, van der Valk and colleagues presented an analysis of 880 patients from this registry. After a mean follow-up of 3.3 years, 25.3% of patients developed a local regrowth in the first 2 years of follow up and the regrowth was located in the bowel wall in 97% of cases. The 5-year overall survival was reported to be 85% and diseasespecific survival was 94% (106). A 2017 meta-analysis by Dossa et al. of observational studies revealed a pooled lower local recurrence rate of 15.7% as compared to the IWWD registry (115). This group reported a comparable overall recurrence rate in the wait and watch group versus the surgery group, but the

disease-free survival was significantly better in the surgery group (HR 0.47, 95% CI 0.28-0.78).

A Danish, single-centric, prospective, single-arm study evaluated the wait and watch approach specifically for low rectal cancers, T2 or T3, N0-N1 adenocarcinoma in the lower 6 cm of the rectum (116). At a median follow-up of 23.9 months, the local recurrence rate at 1 year was 15.5%. A propensity-score matched cohort analysis by a UK group reported an analysis of 129 patients managed by the wait-and-watch approach and reported a local regrowth rate of 34% at a follow-up of 33 months (117). This study reported a comparable 3-year survival rate between the wait and watch group and the surgery group.

From an Indian standpoint, a single-centric, retrospective study from TATA, Mumbai evaluated the wait-and-watch approach in patients (n=36) who had a near-complete CR (nCR) or cCR after neoadjuvant chemoradiation for low-lying rectal cancers (118). The local regrowth rate was reported to be 17% at a median follow-up of 35 months. The same group also evaluated a related question on the impact of delaying surgery (>12 weeks) after chemoradiation in a retrospective analysis of 161 patients (119). Delaying surgery by >12 weeks led to more blood loss and significantly less sphincter preservation, but the oncological outcomes were very similar to those patients who underwent surgery <12 weeks after neoadjuvant treatment (119). International guidelines have not addressed this issue and there is no clear guidance on the selection of patients for the wait-andwatch approach.

## Conclusion

The expert group has created 12 consensus statements, to be used as a guidance document, for the benefit of young surgeons who are/will be managing rectal cancer in Indian settings. The majority of questions are related to routine clinical practice and the expert panel has tried to create clear guidance for our young peers. Consensus statement 8 specifically calls out trained and experienced surgeons to collaborate and generate multicentric clinical evidence and create a database for clinical outcomes related to radical rectal surgery. Similarly, for transanal-TME in Indian settings, the group has created recommendations for the training of surgeons in this new technique.

It will be vital to disseminate these to community surgical oncologists and encourage in-clinic application. The expert panel aims to reconvene and update these guidelines once local clinical evidence is available.

#### Data availability statement

The original contributions presented in the study are included in the article/supplementary material. Further inquiries can be directed to the corresponding author.

### Author contributions

All authors contributed to the study conception, design and analysis of data. All authors critically reviewed all manuscript drafts and provided comments. All authors gave their approval for the final version to be published. SP is the guarantor of this work and as such takes full responsibility for the integrity of the data and the accuracy of the data analysis.

### Funding

This work was supported by the grants from Intuitive Surgical, California, US.

### Acknowledgments

We thank Catalyst Clinical Services Pvt. Ltd. for its editorial assistance during the submission of this manuscript.

### Conflict of interest

AD and SM are employees of Intuitive Surgical, California, US. The remaining authors declare that the research was conducted in the absence of any commercial or financial relationships that could be construed as a potential conflict of interest.

### Publisher's note

All claims expressed in this article are solely those of the authors and do not necessarily represent those of their affiliated organizations, or those of the publisher, the editors and the reviewers. Any product that may be evaluated in this article, or claim that may be made by its manufacturer, is not guaranteed or endorsed by the publisher.

## References

1. Globocan 2020 report . Available at: https://gco.iarc.fr/today/data/factsheets/populations/900-world-fact-sheets.pdf (Accessed April 28, 2022).

2. Report of national cancer registry programme 2020- national cancer research programme . Available at: https://main.icmr.nic.in/sites/default/files/reports/ NCRP\_2020\_2012\_16.pdf (Accessed April 28, 2022).

3. National comprehensive cancer network (NCCN) guidelines- rectal cancer version 1.0 (2022). Available at: https://www.nccn.org/professionals/physician\_gls/pdf/rectal.pdf (Accessed April 28, 2022).

4. You YN, Hardiman KM, Bafford A, Poylin V, Francone TD, Davis K, et al. The American society of colon and rectal surgeons clinical practice guidelines for the management of rectal cancer. *Dis Colon Rectum* (2020) 63(9):1191–222. doi: 10.1097/DCR.00000000001762

5. Weiser MR. AJCC 8th edition: Colorectal cancer. Ann Surg Oncol (2018) 25 (6):1454–5. doi: 10.1245/s10434-018-6462-1

6. Phillips B. Oxford Centre for evidence-based medicine levels of evidence (2009). Available at: https://www.cebm.net/2009/06/oxford-centre-evidence-based-medicine-levels-evidence-march-2009 (Accessed April 28, 2022).

7. Niederberger M, Spranger J. Delphi Technique in health sciences: A map. Front Public Health (2020) 8:457. doi: 10.3389/fpubh.2020.00457

8. Guyatt GH, Oxman AD, Vist GE, Kunz R, Falck-Ytter Y, Alonso-Coello P, et al. GRADE: an emerging consensus on rating quality of evidence and strength of recommendations. *BMJ* (2008) 336(7650):924–6. doi: 10.1136/bmj.39489.470347.AD

9. Taylor FG, Quirke P, Heald RJ, Moran BJ, Blomqvist L, Swift IR, et al. Preoperative magnetic resonance imaging assessment of circumferential resection margin predicts disease-free survival and local recurrence: 5-year follow-up results of the MERCURY study. *J Clin Oncol* (2014) 32(1):34–43. doi: 10.1200/ JCO.2012.45.3258

10. Battersby NJ, How P, Moran B, Stelzner S, West NP, Branagan G, et al. Prospective validation of a low rectal cancer magnetic resonance imaging staging system and development of a local recurrence risk stratification model: The MERCURY II study. *Ann Surg* (2016) 263(4):751-60. doi: 10.1097/SLA.000000000001193

11. Zhang G, Cai YZ, Xu GH. Diagnostic accuracy of MRI for assessment of T category and circumferential resection margin involvement in patients with rectal cancer: A meta-analysis. *Dis Colon Rectum* (2016) 59(8):789–99. doi: 10.1097/DCR.0000000000611

12. Faletti R, Gatti M, Arezzo A, Stola S, Benedini MC, Bergamasco L, et al. Preoperative staging of rectal cancer using magnetic resonance imaging: Comparison with pathological staging. *Minerva Chir.* (2018) 73(1):13–9. doi: 10.23736/S0026-4733.17.07392-8

13. Wolberink SV, Beets-Tan RG, de Haas-Kock DF, Span MM, van de Jagt EJ, van de Velde CJ, et al. Conventional CT for the prediction of an involved circumferential resection margin in primary rectal cancer. *Dig Dis* (2007) 25 (1):80–5. doi: 10.1159/000099174

14. Ashraf S, Hompes R, Slater A, Lindsey I, Bach S, Mortensen NJ, et al. A critical appraisal of endorectal ultrasound and transanal endoscopic microsurgery and decision-making in early rectal cancer. *Colorect Dis* (2012) 14(7):821–6. doi: 10.1111/j.1463-1318.2011.02830.x

15. Marusch F, Koch A, Schmidt U, Zippel R, Kuhn R, Wolff S, et al. Routine use of transrectal ultrasound in rectal carcinoma: Results of a prospective multicenter study. *Endoscopy* (2002) 34(5):385–90. doi: 10.1055/ s-2002-25292

16. Bipat S, Glas AS, Slors FJ, Zwinderman AH, Bossuyt PM, Stoker J. Rectal cancer: local staging and assessment of lymph node involvement with endoluminal US, CT, and MR imaging–a meta-analysis. *Radiology* (2004) 232(3):773–83. doi: 10.1148/radiol.2323031368

17. Choi DJ, Kwak JM, Kim J, Woo SU, Kim SH. Preoperative chest computerized tomography in patients with locally advanced mid or lower rectal cancer: its role in staging and impact on treatment strategy. *J Surg Oncol* (2010) 102 (6):588–92. doi: 10.1002/jso.21651

18. Ramos E, Valls C, Martinez L, Lladó L, Torras J, Ruiz S, et al. Preoperative staging of patients with liver metastases of colorectal carcinoma. does PET/CT really add something to multidetector CT? *Ann Surg Oncol* (2011) 18(9):2654–61. doi: 10.1245/s10434-011-1670-y

19. Agrawal A, Kazi M, Gori J, Dev I, Rangarajan V, Veer A, et al. Prospective study to assess the role of FDG PET/CT in detecting systemic metastatic spread in rectal cancers with lateral pelvic lymph nodes. *Eur J Surg Oncol* (2022) 48(5):1093–9. doi: 10.1016/j.ejso.2021.12.019

20. Chen HY, Feng LL, Li M, Ju HQ, Ding Y, Lan M, et al. College of American pathologists tumor regression grading system for long-term outcome in patients

with locally advanced rectal cancer. Oncologist (2021) 26(5):e780–93. doi: 10.1002/ onco.13707

21. Hiotis SP, Weber SM, Cohen AM, Minsky BD, Paty PB, Guillem JG, et al. Assessing the predictive value of clinical complete response to neoadjuvant therapy for rectal cancer: An analysis of 488 patients. *J Am Coll Surg* (2002) 194(2):131–5. doi: 10.1016/s1072-7515(01)01159-0

22. Smith FM, Chang KH, Sheahan K, Hyland J, O'Connell PR, Winter DC. The surgical significance of residual mucosal abnormalities in rectal cancer following neoadjuvant chemoradiotherapy. *Br J Surg* (2012) 99(7):993–1001. doi: 10.1002/bjs.8700

23. Patra A, Baheti AD, Ankathi SK, Desouza A, Engineer R, Ostwal V, et al. Can post-treatment MRI features predict pathological circumferential resection margin (pCRM) involvement in low rectal tumors. *Indian J Surg Oncol* (2020) 11 (4):720–5. doi: 10.1007/s13193-020-01218-z

24. Pangarkar S, Mistry K, Choudhari A, Smriti V, Ahuja A, Katdare A, et al. Accuracy of MRI for nodal restaging in rectal cancer: A retrospective study of 166 cases. *Abdom Radiol (NY)* (2021) 46(2):498–505. doi: 10.1007/s00261-020-02708-y

25. Hanly AM, Ryan EM, Rogers AC, McNamara DA, Madoff RD, Winter DC, et al. Multicenter evaluation of rectal cancer ReImaging pOst neoadjuvant (MERRION) therapy. *Ann Surg* (2014) 259(4):723-7. doi: 10.1097/SLA.0b013e31828f6c91

26. Jaffe TA, Neville AM, Bashir MR, Uronis HE, Thacker JM. Is follow-up CT imaging of the chest and abdomen necessary after preoperative neoadjuvant therapy in rectal cancer patients without evidence of metastatic disease at diagnosis? *Colorect Dis* (2013) 15(11):e654–8. doi: 10.1111/codi.12372

27. Singhal N, Vallam K, Engineer R, Ostwal V, Arya S, Saklani A. Restaging after neoadjuvant chemoradiation in rectal cancers: Is histology the key in patient selection? J Gastrointest Oncol (2016) 7(3):360–4. doi: 10.21037/jgo.2016.01.08

28. Christoforidis D, Cho HM, Dixon MR, Mellgren AF, Madoff RD, Finne CO. Transanal endoscopic microsurgery versus conventional transanal excision for patients with early rectal cancer. *Ann Surg* (2009) 249(5):776–82. doi: 10.1097/SLA.0b013e3181a3e54b

29. Clancy C, Burke JP, Albert MR, O'Connell PR, Winter DC. Transanal endoscopic microsurgery versus standard transanal excision for the removal of rectal neoplasms: A systematic review and meta-analysis. *Dis Colon Rectum* (2015) 58(2):254–61. doi: 10.1097/DCR.000000000000309

30. De Graaf EJ, Doornebosch PG, Tollenaar RA, Meershoek-Klein Kranenbarg E, de Boer AC, Bekkering FC, et al. Transanal endoscopic microsurgery versus total mesorectal excision of T1 rectal adenocarcinomas with curative intention. *Eur J Surg Oncol* (2009) 35(12):1280–5. doi: 10.1016/j.ejso.2009.05.001

31. Ganai S, Kanumuri P, Rao RS, Alexander AI. Local recurrence after transanal endoscopic microsurgery for rectal polyps and early cancers. *Ann Surg Oncol* (2006) 13(4):547–56. doi: 10.1245/ASO.2006.04.010

32. Doornebosch PG, Ferenschild FT, de Wilt JH, Dawson I, Tetteroo GW, de Graaf EJ. Treatment of recurrence after transanal endoscopic microsurgery (TEM) for T1 rectal cancer. *Dis Colon Rectum* (2010) 53(9):1234–9. doi: 10.1007/DCR.0b013e3181e73f33

33. Levic K, Bulut O, Hesselfeldt P, Bülow S. The outcome of rectal cancer after early salvage TME following TEM compared with primary TME: Acase-matched study. *Tech Coloproctol* (2013) 17(4):397–403. doi: 10.1007/s10151-012-0950-2

34. Lezoche E, Guerrieri M, Paganini AM, D'Ambrosio G, Baldarelli M, Lezoche G, et al. Transanal endoscopic versus total mesorectal laparoscopic resections of T2-N0 low rectal cancers after neoadjuvant treatment: A prospective randomized trial with a 3-years minimum follow-up period. *Surg Endosc* (2005) 19(6):751–6. doi: 10.1007/s00464-004-8930-x

35. Lezoche G, Baldarelli M, Guerrieri M, Paganini AM, De Sanctis A, Bartolacci S, et al. A prospective randomized study with a 5-year minimum follow-up evaluation of transanal endoscopic microsurgery versus laparoscopic total mesorectal excision after neoadjuvant therapy. *Surg Endosc* (2008) 22(2):352–8. doi: 10.1007/s00464-007-5966-y

36. Stijns RCH, de Graaf EJR, Punt CJA, Nagtegaal ID, Nuyttens JJME, van Meerten E, et al. Long-term oncological and functional outcomes of chemoradiotherapy followed by organ-sparing transanal endoscopic microsurgery for distal rectal cancer. The CARTS study. *JAMA Surg* (2019) 154 (1):47–54. doi: 10.1001/jamasurg.2018.3752

37. Ahmad NZ, Abbas MH, Abunada MH, Parvaiz A. A meta-analysis of transanal endoscopic microsurgery versus total mesorectal excision in the treatment of rectal cancer. Surg J (N Y) (2021) 7(3):e241–50. doi: 10.1055/s-0041-1735587

38. Bach SP, Gilbert A, Brock K, Korsgen S, Geh I, Hill J, et al. Radical surgery versus organ preservation *via* short-course radiotherapy followed by transanal endoscopic microsurgery for early-stage rectal cancer (TREC): A randomised,

open-label feasibility study. Lancet Gastroenterol Hepatol (2021) 6(2):92-105. doi: 10.1016/S2468-1253(20)30333-2

39. Mehraj A, Saqib N, Wani R, Chowdri N, Parray F, Khan M. Transanal minimal invasive surgery (TAMIS): Safety and feasibility for the resection of benign and malignant lesions of the rectum. *Turk J Surg* (2021) 37(1):6–12. doi: 10.47717/ turkjsurg.2021.5057

40. Quirke P, Steele R, Monson J, Grieve R, Khanna S, Couture J, et al. Effect of the plane of surgery achieved on local recurrence in patients with operable rectal cancer: a prospective study using data from the MRC CR07 and NCIC-CTG CO16 randomised clinical trial. *Lancet* (2009) 373(9666):821–8. doi: 10.1016/S0140-6736 (09)60485-2

41. Kitz J, Fokas E, Beissbarth T, Ströbel P, Wittekind C, Hartmann A, et al. Association of plane of total mesorectal excision with prognosis of rectal cancer: Secondary analysis of the CAO/ARO/AIO-04 phase 3 randomized clinical trial. *JAMA Surg* (2018) 153(8):e181607. doi: 10.1001/jamasurg.2018.1607

42. Morikawa E, Yasutomi M, Shindou K, Matsuda T, Mori N, Hida J, et al. Distribution of metastatic lymph nodes in colorectal cancer by the modified clearing method. *Dis Colon Rectum* (1994) 37(3):219–23. doi: 10.1007/BF02048158

43. Hida J, Yasutomi M, Maruyama T, Fujimoto K, Uchida T, Okuno K. Lymph node metastases detected in the mesorectum distal to carcinoma of the rectum by the clearing method: Justification of total mesorectal excision. *J Am Coll Surg* (1997) 184(6):584–8.

44. Lopez-Kostner F, Lavery IC, Hool GR, Rybicki LA, Fazio VW. Total mesorectal excision is not necessary for cancers of the upper rectum. *Surgery* (1998) 124(4):612–7. doi: 10.1067/msy.1998.91361

45. Bhamre R, Mitra A, Tamankar A, Desouza A, Saklani A. Impact of length of distal margin on outcomes following sphincter preserving surgery for middle and lower third rectal cancers. *Indian J Surg Oncol* (2019) 10(2):335–41. doi: 10.1007/s13193-019-00888-8

46. Enker WE, Merchant N, Cohen AM, Lanouette NM, Swallow C, Guillem J, et al. Safety and efficacy of low anterior resection for rectal cancer: 681 consecutive cases from a specialty service. *Ann Surg* (1999) 230(4):544–52. doi: 10.1097/00000658-199910000-00010

47. Kim JC, Yu CS, Lim SB, Kim CW, Kim JH, Kim TW. Abdominoperineal resection and low anterior resection: Comparison of long-term oncologic outcome in matched patients with lower rectal cancer. *Int J Colorect Dis* (2013) 28(4):493–501. doi: 10.1007/s00384-012-1590-8

48. Påhlman L, Bohe M, Cedermark B, Dahlberg M, Lindmark G, Sjödahl R, et al. The Swedish rectal cancer registry. *Br J Surg* (2007) 94(10):1285–92. doi: 10.1002/bjs.5679

49. den Dulk M, Putter H, Collette L, Marijnen CAM, Folkesson J, Bosset JF, et al. The abdominoperineal resection itself is associated with an adverse outcome: The European experience based on a pooled analysis of five European randomised clinical trials on rectal cancer. *Eur J Cancer* (2009) 45(7):1175–83. doi: 10.1016/j.ejca.2008.11.039

50. How P, Shihab O, Tekkis P, Brown G, Quirke P, Heald R, et al. A systematic review of cancer related patient outcomes after anterior resection and abdominoperineal excision for rectal cancer in the total mesorectal excision era. *Surg Oncol* (2011) 20(4):e149–55. doi: 10.1016/j.suronc.2011.05.001

51. Luvisetto F, Shamali A, Rutgers MLW, Flashman K, Khan JS. Sphincter preservation in patients with low rectal cancer: Striking the right oncological balance. *Discovery Oncol* (2021) 12(1):7. doi: 10.1007/s12672-021-00400-1

52. Russell MM, Ganz PA, Lopa S, Yothers G, Ko CY, Arora A, et al. Comparative effectiveness of sphincter-sparing surgery versus abdominoperineal resection in rectal cancer: Patient-reported outcomes in national surgical adjuvant breast and bowel project randomized trial r-04. *Ann Surg* (2015) 261(1):144–8. doi: 10.1097/SLA.00000000000594

53. Di Betta E, D'Hoore A, Filez L, Penninckx F. Sphincter saving rectum resection is the standard procedure for low rectal cancer. *Int J Colorect Dis* (2003) 18(6):463–9. doi: 10.1007/s00384-002-0474-8

54. Guillem JG. Ultra-low anterior resection and coloanal pouch reconstruction for carcinoma of the distal rectum. *World J Surg* (1997) 21(7):721–7. doi: 10.1007/s002689900297

55. Engel J, Kerr J, Schlesinger-Raab A, Eckel R, Sauer H, Hölzel D. Quality of life in rectal cancer patients: A four-year prospective study. *Ann Surg* (2003) 238 (2):203–13. doi: 10.1097/01.sla.0000080823.38569.b0

56. Hashiguchi Y, Muro K, Saito Y, Ito Y, Ajioka Y, Hamaguchi T, et al. Japanese Society for cancer of the colon and rectum (JSCCR) guidelines 2019 for the treatment of colorectal cancer. *Int J Clin Oncol* (2020) 25(1):1–42. doi: 10.1007/s10147-019-01485-z

57. Saito N, Ono M, Sugito M, Ito M, Morihiro M, Kosugi C, et al. Early results of intersphincteric resection for patients with very low rectal cancer: An active approach to avoid a permanent colostomy. *Dis Colon Rectum* (2004) 47(4):459–66. doi: 10.1007/s10350-003-0088-4

58. Rullier E, Laurent C, Bretagnol F, Rullier A, Vendrely V, Zerbib F. Sphincter-saving resection for all rectal carcinomas: The end of the 2-cm distal rule. *Ann Surg* (2005) 241(3):465-9. doi: 10.1097/01.sla. 0000154551.06768.el

59. Sakr A, Yang SY, Kang JH, ChoMS, Han YD, Min BS, et al. Oncologic safety and bowel function after ultralow anterior resection with or without intersphincteric resection for low lying rectal cancer: Comparative cross sectional study. *J Surg Oncol* (2019) 3:365–74. doi: 10.1002/jso.25791

60. Gori J, Kazi M, Rajkumar B, Bhuta P, Ankathi SK, Desouza A, et al. Comparative study of functional outcomes between ultra-low anterior resection and inter-sphincteric resection: A propensity matched analysis. *ANZ J Surg* (2022) 92(1-2):151–6. doi: 10.1111/ans.17405

61. West NP, Anderin C, Smith KJ, Holm T, Quirke P. European Extralevator abdominoperineal excision study group. multicentre experience with extralevator abdominoperineal excision for low rectal cancer. *Br J Surg* (2010) 97(4):588–99. doi: 10.1002/bjs.6916

62. Chen Y, Chi P. Meta-analysis of extralevator abdominoperineal excision for rectal cancer. *Zhonghua Wei Chang Wai Ke Za Zhi* (2017) 20(3):326–32.

63. Negoi I, Hostiuc S, Paun S, Negoi RI, Beuran M. Extralevator vs conventional abdominoperineal resection for rectal cancer-a systematic review and meta-analysis. *Am J Surg* (2016) 212(3):511–26. doi: 10.1016/j.amjsurg.2016.02.022

64. Ortiz H, Ciga MA, Armendariz P, Kreisler E, Codina-Cazador A, Gomez-Barbadillo J, et al. Multicentre propensity score-matched analysis of conventional versus extended abdominoperineal excision for low rectal cancer. *Br J Surg* (2014) 101(7):874–82. doi: 10.1002/bjs.9522

65. Zhou X, Sun T, Xie H, Zhang Y, Zeng H, Fu W. Extralevator abdominoperineal excision for low rectal cancer: A systematic review and metaanalysis of the short-term outcome. *Colorect Dis* (2015) 17(6):474–81. doi: 10.1111/ codi.12921

66. Shen Z, Ye Y, Zhang X, Xie Q, Yin M, Yang X, et al. Prospective controlled study of the safety and oncological outcomes of ELAPE procure with definitive anatomic landmarks versus conventional APE for lower rectal cancer. *Eur J Surg Oncol* (2015) 41(4):472–7. doi: 10.1016/j.ejso.2015.01.017

67. Han JG, Wang ZJ, Wei GH, Gao ZG, Yang Y, Zhao BC. Randomized clinical trial of conventional versus cylindrical abdominoperineal resection for locally advanced lower rectal cancer. *Am J Surg* (2012) 204(3):274–82. doi: 10.1016/j.amjsurg.2012.05.001

68. Zheng Y, Han JG, Wang ZJ, Gao ZG, Wei GH, Zhai ZW, et al. Preliminary outcome of individualized abdominoperineal excision for locally advanced low rectal cancer. *Chin Med J (Engl)* (2018) 131(11):1268–74. doi: 10.4103/0366-6999.232810

69. de Jesus JP, Valadão M, de Castro Araujo RO, Cesar D, Linhares E, Iglesias AC. The circumferential resection margins status: A comparison of robotic, laparoscopic and open total mesorectal excision for mid and low rectal cancer. *Eur J Surg Oncol* (2016) 42(6):808–12. doi: 10.1016/j.ejso.2016.03.002

70. Somashekhar SP, Deshpande AY, Ashwin KR, Gangasani R, Kumar R, Shetty S. Comparative evaluation of the short-term treatment outcomes between open, laparoscopic- and robotic-assisted surgical approaches for rectal cancer treatment. *Indian J Surg Oncol* (2020) 11(4):649–52. doi: 10.1007/s13193-020-01137-z

71. Bonjer HJ, Deijen CL, Abis GA, Cuesta MA, van der Pas MH, de Lange-de Klerk ES, et al. A randomized trial of laparoscopic versus open surgery for rectal cancer. *N Engl J Med* (2015) 372(14):1324–32. doi: 10.1056/NEJMoa1414882

72. Jeong SY, Park JW, Nam BH, Kim S, Kang SB, Lim SB, et al. Open versus laparoscopic surgery for mid-rectal or low-rectal cancer after neoadjuvant chemoradiotherapy (COREAN trial): Survival outcomes of an open-label, non-inferiority, randomised controlled trial. *Lancet Oncol* (2014) 15(7):767-74. doi: 10.1016/S1470-2045(14)70205-0

73. Fleshman J, Branda M, Sargent DJ, Boller AM, George V, Abbas M, et al. Effect of laparoscopic-assisted resection vs open resection of stage II or III rectal cancer on pathologic outcomes: The ACOSOG Z6051 randomized clinical trial. *JAMA* (2015) 314(13):1346–55. doi: 10.1001/jama.2015.10529

74. Stevenson AR, Solomon MJ, Lumley JW, Hewett P, Clouston AD, Gebski VJ, et al. Effect of laparoscopic-assisted resection vs open resection on pathological outcomes in rectal cancer: The ALaCaRT randomized clinical trial. *JAMA* (2015) 314(13):1356–63. doi: 10.1001/jama.2015.12009

75. Somashekhar SP, Ashwin KR, Rajashekhar J, Zaveri S. Prospective randomized study comparing robotic-assisted surgery with traditional laparotomy for rectal cancer-Indian study. *Indian J Surg* (2015) 77(Suppl 3):788–94. doi: 10.1007/s12262-013-1003-4

76. Liao G, Li YB, Zhao Z, Li X, Deng H, Li G. Robotic-assisted surgery versus open surgery in the treatment of rectal cancer: The current evidence. *Sci Rep* (2016) 6:26981. doi: 10.1038/srep26981

77. Midura EF, Hanseman DJ, Hoehn RS, Davis BR, Abbott DE, Shah SA, et al. The effect of surgical approach on short-term oncologic outcomes in rectal cancer surgery. *Surgery* (2015) 158(2):453–9. doi: 10.1016/j.surg.2015.02.020

78. Simillis C, Lal N, Thoukididou SN, Kontovounisios C, Smith JJ, Hompes R, et al. Open versus laparoscopic versus robotic versus transanal mesorectal excision for rectal cancer: A systematic review and network meta-analysis. *Ann Surg* (2019) 270(1):59–68. doi: 10.1097/SLA.00000000003227

79. Jayne D, Pigazzi A, Marshall H, Croft J, Corrigan N, Copeland J, et al. Effect of robotic-assisted vs conventional laparoscopic surgery on risk of conversion to open laparotomy among patients undergoing resection for rectal cancer: The ROLARR randomized clinical trial. *JAMA* (2017) 318(16):1569–80. doi: 10.1001/jama.2017.7219

80. Corrigan N, Marshall H, Croft J, Copeland J, Jayne D, Brown J. Exploring and adjusting for potential learning effects in ROLARR: a randomised controlled trial comparing robotic-assisted vs. *stand laparosc Surg rectal Cancer resect Trials* (2018) 19(1):339. doi: 10.1186/s13063-018-2726-0

81. Matsuyama T, Endo H, Yamamoto H, Takemasa I, Uehara K, Hanai T, et al. Outcomes of robot-assisted versus conventional laparoscopic low anterior resection in patients with rectal cancer: Propensity-matched analysis of the national clinical database in Japan. *BJS Open* (2021) 5(5):zrab083. doi: 10.1093/ bjsopen/zrab083

82. Safiejko K, Tarkowski R, Koselak M, Juchimiuk M, Tarasik A, Pruc M, et al. Robotic-assisted vs. standard laparoscopic surgery for rectal cancer resection: A systematic review and meta-analysis of 19,731 patients. *Cancers (Basel)* (2021) 14 (1):180. doi: 10.3390/cancers14010180

83. Sugoor P, Verma K, Chaturvedi A, Kannan S, Desouza A, Ostwal V, et al. Robotic versus laparoscopic sphincter-preserving total mesorectal excision: A propensity case-matched analysis. *Int J Med Robot* (2019) 15(1):e1965. doi: 10.1002/rcs.1965

84. Milone M, Manigrasso M, Anoldo P, D'Amore A, Elmore U, Giglio MC, et al. The role of robotic visceral surgery in patients with adhesions: A systematic review and meta-analysis. *J Pers Med* (2022) 12(2):307. doi: 10.3390/jpm12020307

85. Fujii S, Ishibe A, Ota M, Suwa H, Watanabe J, Kunisaki C, et al. Short-term and long-term results of a randomized study comparing high tie and low tie inferior mesenteric artery ligation in laparoscopic rectal anterior resection: Subanalysis of the HTLT (High tie vs. low tie) study. *Surg Endosc* (2019) 33 (4):1100-10. doi: 10.1007/s00464-018-6363-1

86. Hajibandeh S, Hajibandeh S, Maw A. Meta-analysis and trial sequential analysis of randomized controlled trials comparing high and low ligation of the inferior mesenteric artery in rectal cancer surgery. *Dis Colon Rectum* (2020) 63 (7):988–99. doi: 10.1097/DCR.000000000001693

87. Bai X, Zhang CD, Pei JP, Dai DQ. Genitourinary function and defecation after colorectal cancer surgery with low- and high-ligation of the inferior mesenteric artery: A meta-analysis. *World J Gastrointest Surg* (2021) 13(8):871-84. doi: 10.4240/wjgs.v13.i8.871

88. Somashekhar SP, Reddy GRK, Deshpande AY, Ashwin KR, Kumar R. A prospective study of real-time identification of line of transection in robotic colorectal cancer surgery by ICG. *J Robot Surg* (2021) 15(3):369–74. doi: 10.1007/s11701-020-01095-2

89. Sylla P, Rattner DW, Delgado S, Lacy AM, transanal rectal cancer resection using transanal endoscopic microsurgery NOTES. And laparoscopic assistance. *Surg Endosc* (2010) 24(5):1205–10. doi: 10.1007/s00464-010-0965-6

90. Chen WH, Kang L, Luo SL, Zhang XW, Huang Y, Liu ZH, et al. Transanal total mesorectal excision assisted by single-port laparoscopic surgery for low rectal cancer. *Tech Coloproctol* (2015) 19(9):527–34. doi: 10.1007/s10151-015-1342-1

91. Piątkowski J, Jackowski M, Szeliga J, Nowak M. Transanal total mesorectal excision (TATME) - preliminary findings. *Wideochir Inne Tech Maloinwazyjne* (2015) 10(3):495–8. doi: 10.5114/wiitm.2015.54060

92. Rubinkiewicz M, Nowakowski M, Wierdak M, Mizera M, Dembiński M, Pisarska M, et al. Transanal total mesorectal excision for low rectal cancer: A casematched study comparing TaTME versus standard laparoscopic TME. *Cancer Manag Res* (2018) 10:5239–45. doi: 10.2147/CMAR.S181214

93. Denost Q, Loughlin P, Chevalier R, Celerier B, Didailler R, Rullier E. Transanal versus abdominal low rectal dissection for rectal cancer: Long-term results of the bordeaux' randomized trial. *Surg Endosc* (2018) 32(3):1486–94. doi: 10.1007/s00464-017-5836-y

94. Rubinkiewicz M, Truszkiewicz K, Wysocki M, Witowski J, Torbicz G, Nowakowski MM, et al. Evaluation of the learning curve of transanal total mesorectal excision: single-centre experience. Wideochir Inne Tech Maloinwazyjne (2020) 15(1):36–42. doi: 10.5114/wiitm.2019.82733

95. Koedam TWA, Veltcamp Helbach M, van de Ven PM, Kruyt PM, van Heek NT, Bonjer HJ, et al. Transanal total mesorectal excision for rectal cancer: Evaluation of the learning curve. *Tech Coloproctol* (2018) 22(4):279–87. doi: 10.1007/s10151-018-1771-8

96. Lee L, Kelly J, Nassif GJ, deBeche-Adams TC, Albert MR, Monson JRT. Defining the learning curve for transanal total mesorectal excision for rectal adenocarcinoma. *Surg Endosc* (2020) 34(4):1534–42. doi: 10.1007/s00464-018-6360-4

97. Deijen CL, Velthuis S, Tsai A, Mavroveli S, de Lange-de Klerk ES, Sietses C, et al. COLOR III: a multicentre randomised clinical trial comparing transanal TME versus laparoscopic TME for mid and low rectal cancer. *Surg Endosc* (2016) 30 (8):3210–5. doi: 10.1007/s00464-015-4615-x

98. Hu D, Jin P, Hu L, Liu W, Zhang W, Guo T, et al. The application of transanal total mesorectal excision for patients with middle and low rectal cancer: A systematic review and meta-analysis. *Med (Baltimore).* (2018) 97(28):e11410. doi: 10.1097/MD.000000000011410

99. Zeng Z, Luo S, Chen J, Cai Y, Zhang X, Kang L. Comparison of pathological outcomes after transanal versus laparoscopic total mesorectal excision: a prospective study using data from randomized control trial. *Surg Endosc* (2020) 34(9):3956–62. doi: 10.1007/s00464-019-07167-1

100. Zuhdy M, Elmore U, Shams N, Hegazy MAF, Roshdy S, Eldamshety O, et al. Transanal versus laparoscopic total mesorectal excision: A comparative prospective clinical trial from two centers. *J Laparoendosc Adv Surg Tech A*. (2020) 30(7):769–76. doi: 10.1089/lap.2019.0828

101. Penna M, Hompes R, Arnold S, Wynn G, Austin R, Warusavitarne J, et al. TaTME registry collaborative. transanal total mesorectal excision: International registry results of the first 720 cases. *Ann Surg* (2017) 266(1):111–7. doi: 10.1097/SLA.000000000001948

102. Lee L, de Lacy B, Gomez Ruiz M, Liberman AS, Albert MR, Monson JRT, et al. A multicenter matched comparison of transanal and robotic total mesorectal excision for mid and low-rectal adenocarcinoma. *Ann Surg* (2019) 270(6):1110–6. doi: 10.1097/SLA.00000000002862

103. Law WL, Foo DCC. Comparison of early experience of robotic and transanal total mesorectal excision using propensity score matching. *Surg Endosc* (2019) 33(3):757–63. doi: 10.1007/s00464-018-6340-8

104. Kuo LJ, Ngu JC, Chen CC. Transanal total mesorectal excision: is it necessary in the era of robots? *Int J Colorect Dis* (2018) 33(3):341-3. doi: 10.1007/s00384-018-2962-5

105. Paull JO, Pudalov N, Obias V. Medrobotics flex transanal excision of a rectal gastrointestinal stromal tumour: First video of the transanal flex robot used in a human - a video vignette. *Colorect Dis* (2018) 20(11):1048–9. doi: 10.1111/codi.14378

106. Atallah S, Hodges A, Larach SW. Direct target NOTES: Prospective applications for next generation robotic platforms. *Tech Coloproctol* (2018) 22 (5):363–71. doi: 10.1007/s10151-018-1788-z

107. Liu S, Suzuki T, Murray BW, Parry L, Johnson CS, Horgan S, et al. Robotic transanal minimally invasive surgery (TAMIS) with the newest robotic surgical platform: A multi-institutional north American experience. *Surg Endosc* (2019) 33 (2):543–8. doi: 10.1007/s00464-018-6329-3

108. Atallah S. Assessment of a flexible robotic system for endoluminal applications and transanal total mesorectal excision (taTME): Could this be the solution we have been searching for? *Tech Coloproctol* (2017) 21(10):809–14. doi: 10.1007/s10151-017-1697-6

109. van der Valk MJM, Hilling DE, Bastiaannet E, Meershoek-Klein Kranenbarg E, Beets GL, Figueiredo NL, et al. Long-term outcomes of clinical complete responders after neoadjuvant treatment for rectal cancer in the international watch & wait database (IWWD): An international multicentre registry study. *Lancet* (2018) 391(10139):2537–45. doi: 10.1016/S0140-6736(18) 31078-X

110. Rombouts AJM, Al-Najami I, Abbott NL, Appelt A, Baatrup G, Bach S, et al. Can we save the rectum by watchful waiting or TransAnal microsurgery following (chemo) radiotherapy versus total mesorectal excision for early REctal cancer (STAR-TREC study)?: Protocol for a multicentre, randomised feasibility study. *BMJ Open* (2017) 7(12):e019474. doi: 10.1136/bmjopen-2017-019474

111. Adamina M, Buchs NC, Penna M, Hompes RSt.Gallen Colorectal Consensus Expert Group. St.Gallen consensus on safe implementation of transanal total mesorectal excision. *Surg Endosc* (2018) 32(3):1091-103. doi: 10.1007/s00464-017-5990-2

112. Wasmuth HH, Faerden AE, Myklebust TÅ, Pfeffer F, Norderval S, Riis R, et al. Transanal total mesorectal excision for rectal cancer has been suspended in Norway. *Br J Surg* (2020) 107(1):121–30. doi: 10.1002/bjs.11459

113. Fearnhead NS, Acheson AG, Brown SR, Hancock L, Harikrishnan A, Kelly SB, et al. The ACPGBI recommends pause for reflection on transanal total mesorectal excision. *Colorect Dis* (2020) 22(7):745–8. doi: 10.1111/codi.15143

114. Milone M, Adamina M, Arezzo A, Bejinariu N, Boni L, Bouvy N, et al. UEG and EAES rapid guideline: Systematic review, meta-analysis, GRADE assessment and evidence-informed European recommendations on TaTME for rectal cancer. *Surg Endosc* (2022) 36(4):2221–32. doi: 10.1007/s00464-022-09090-4

115. Dossa F, Chesney TR, Acuna SA, Baxter NN. A watch-and-wait approach for locally advanced rectal cancer after a clinical complete response following neoadjuvant chemoradiation: A systematic review and meta-analysis. *Lancet Gastroenterol Hepatol* (2017) 2(7):501–13. doi: 10.1016/S2468-1253(17)30074-2

116. Appelt AL, Pløen J, Harling H, Jensen FS, Jensen LH, Jørgensen JC, et al. High-dose chemoradiotherapy and watchful waiting for distal rectal cancer: a prospective observational study. *Lancet Oncol* (2015) 16(8):919–27. doi: 10.1016/S1470-2045(15)00120-5

117. Renehan AG, Malcomson L, Emsley R, Gollins S, Maw A, Myint AS, et al. Watch-and-wait approach versus surgical resection after chemoradiotherapy for

patients with rectal cancer (the OnCoRe project): A propensity-score matched cohort analysis. Lancet Oncol (2016) 17(2):174-83. doi: 10.1016/S1470-2045(15)00467-2

118. Engineer R, Saklani A, D'souza A, Arya S, Kumar S, Ostwal V, et al. Watch and wait approach after neoadjuvant chemoradiotherapy in rectal cancer: Initial experience in the Indian subcontinent. *Indian J Surg Oncol* (2021) 12(4):664–70. doi: 10.1007/s13193-021-01421-6

119. Kammar P, Chaturvedi A, Sivasanker M, de'Souza A, Engineer R, Ostwal V, et al. Impact of delaying surgery after chemoradiation in rectal cancer: Outcomes from a tertiary cancer centre in India. *J Gastrointest Oncol* (2020) 11 (1):13–22. doi: 10.21037/jgo.2019.12.04